

Suppl. Figure 1. Mucosal sample obtention. Brush samples at different levels of the upper GI tract were obtained during GERD.

A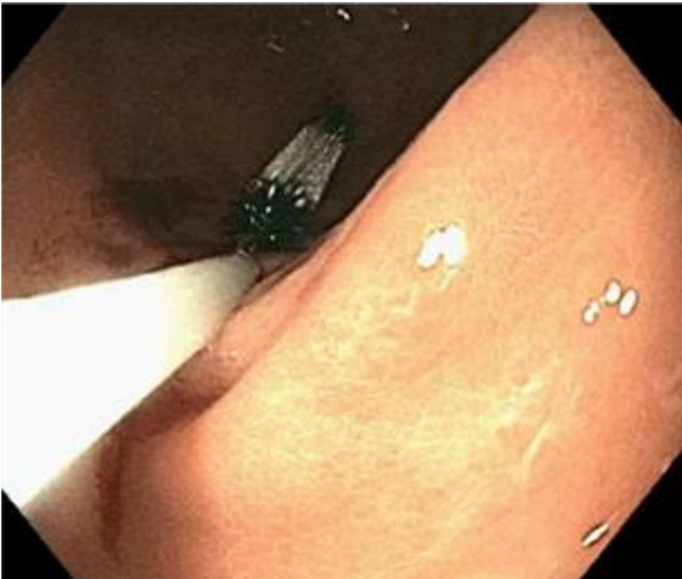 **B**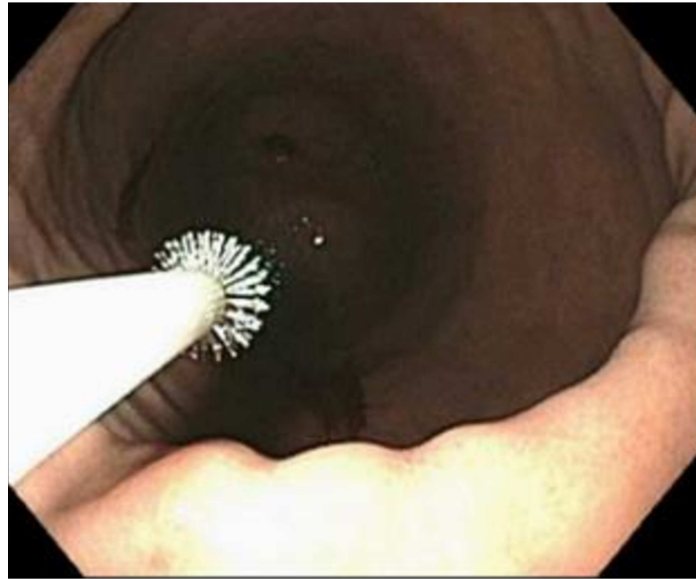 **C**